





Patella Resurfacing: technical aspects

Ali AlBelooshi
MB Bch LRCPSI FRCSC MBA
Orthopedic Consultant
Orthocure Medical Center
A. Professor MBRU & UAEU
Dubai UAE







Objectives

- Demonstrate technical aspect of Patella resurfacing
- 1. Exposure
- 2. Bone cut
- 3. Cementing technique

Approach

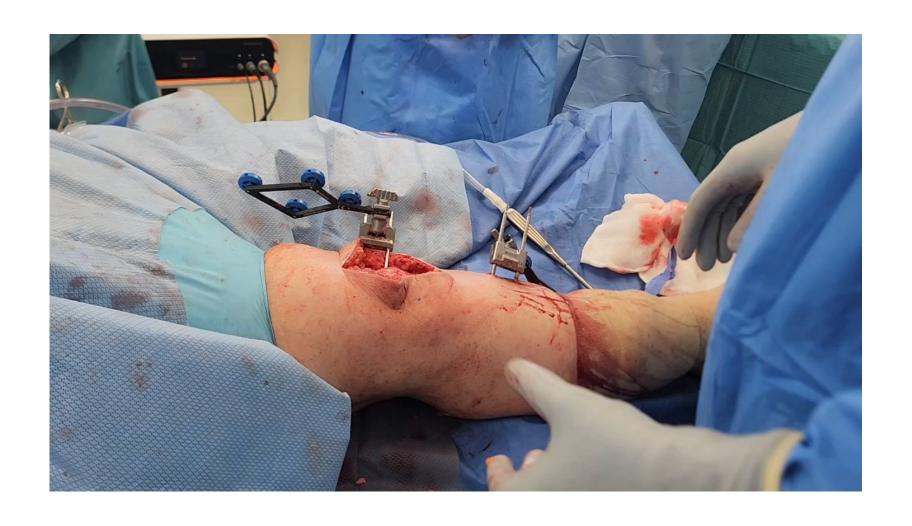

Bone cut preparation

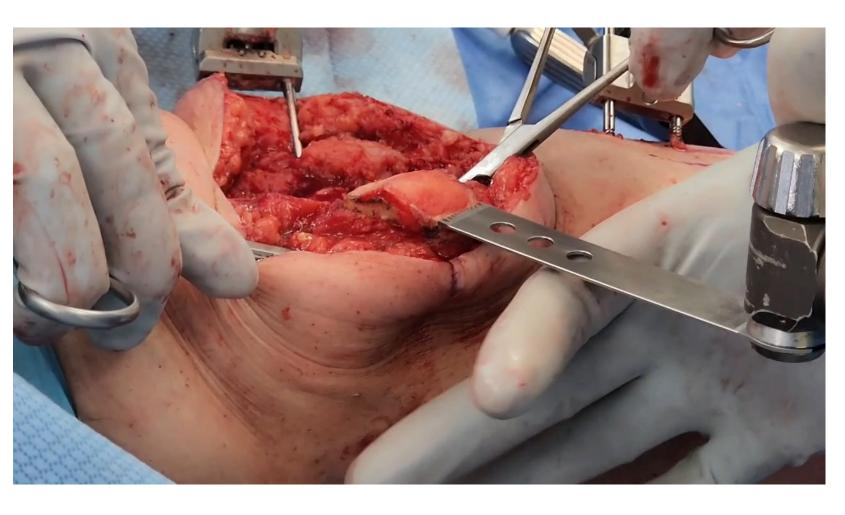

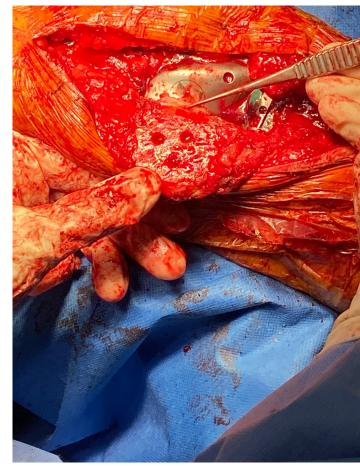

Patellar Button Placement

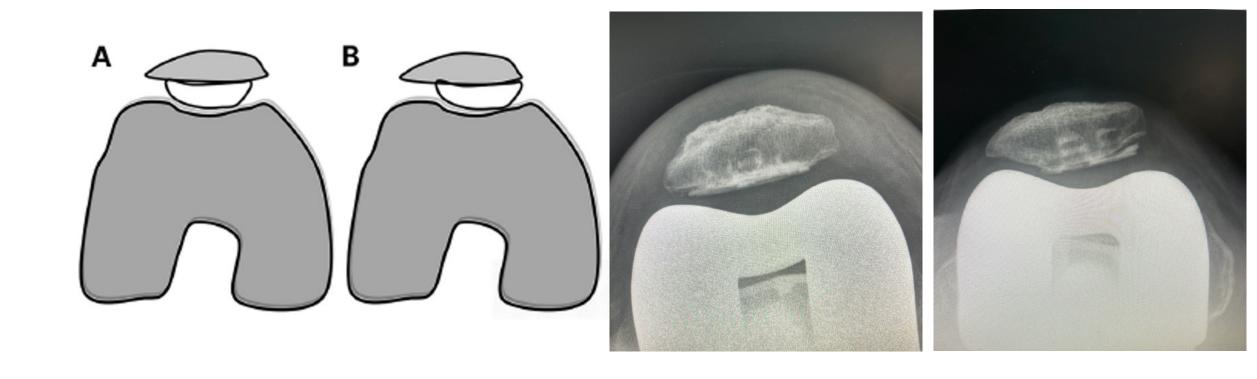

Cementing technique

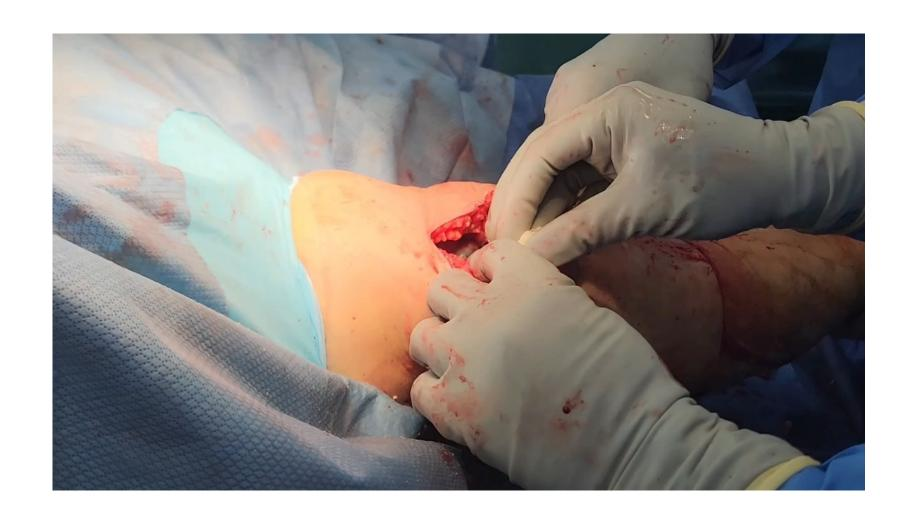

No Thumb sign technique

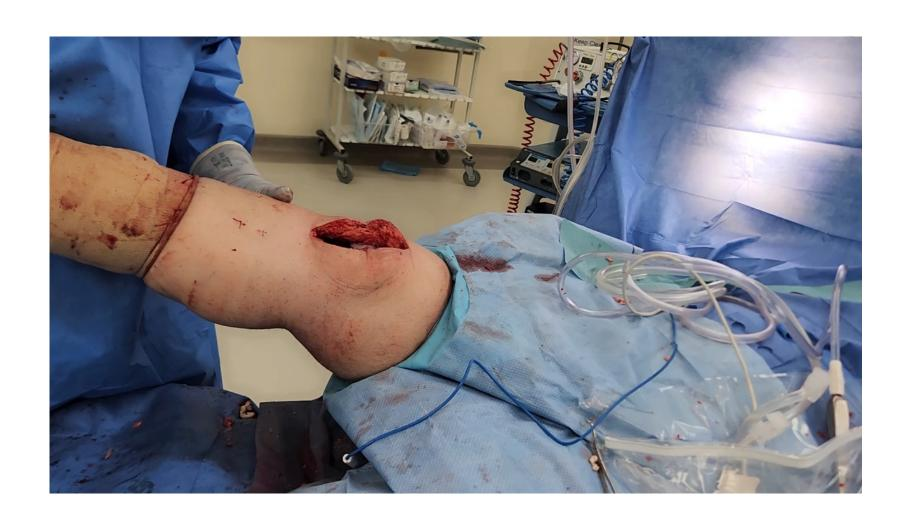

Case example

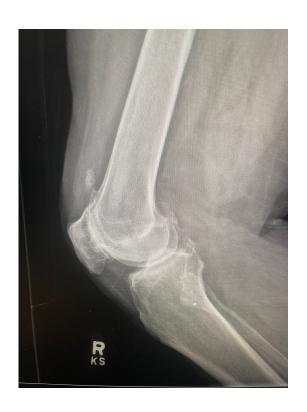

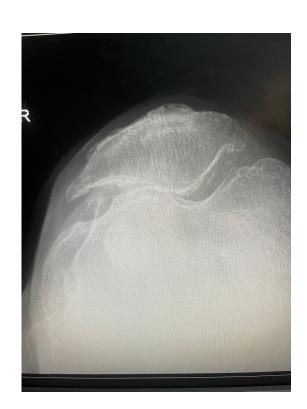

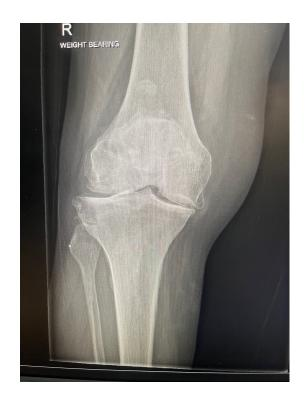

Post OP

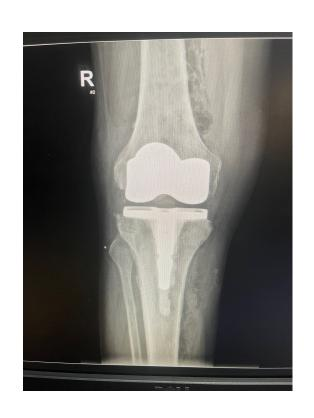

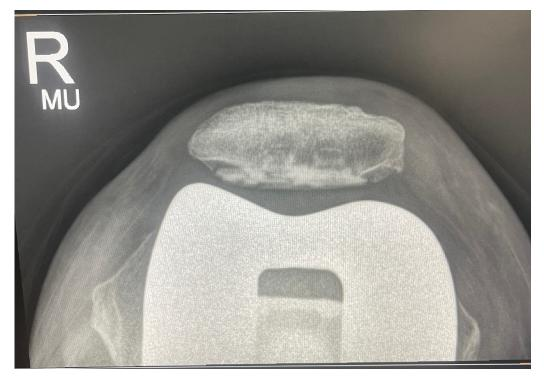

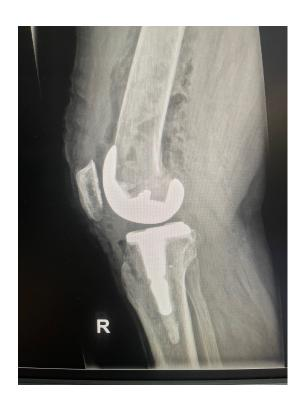

Conclusion

- Patella resurfacing is demanding technique and I prefer to always do it
- Ovoid over stuffing
- Always electrocautery
- Pay attention to cementing the patella
- Check tracking with No thumb sign technique